

***Cureable Cases***

**Before Treatment**

**After Treatment**

**Psoriasis**

Patient: Nishat khushbu Rahman; Age: 5 Years 6 Months; ID: 12709; Disease: Psoriasis





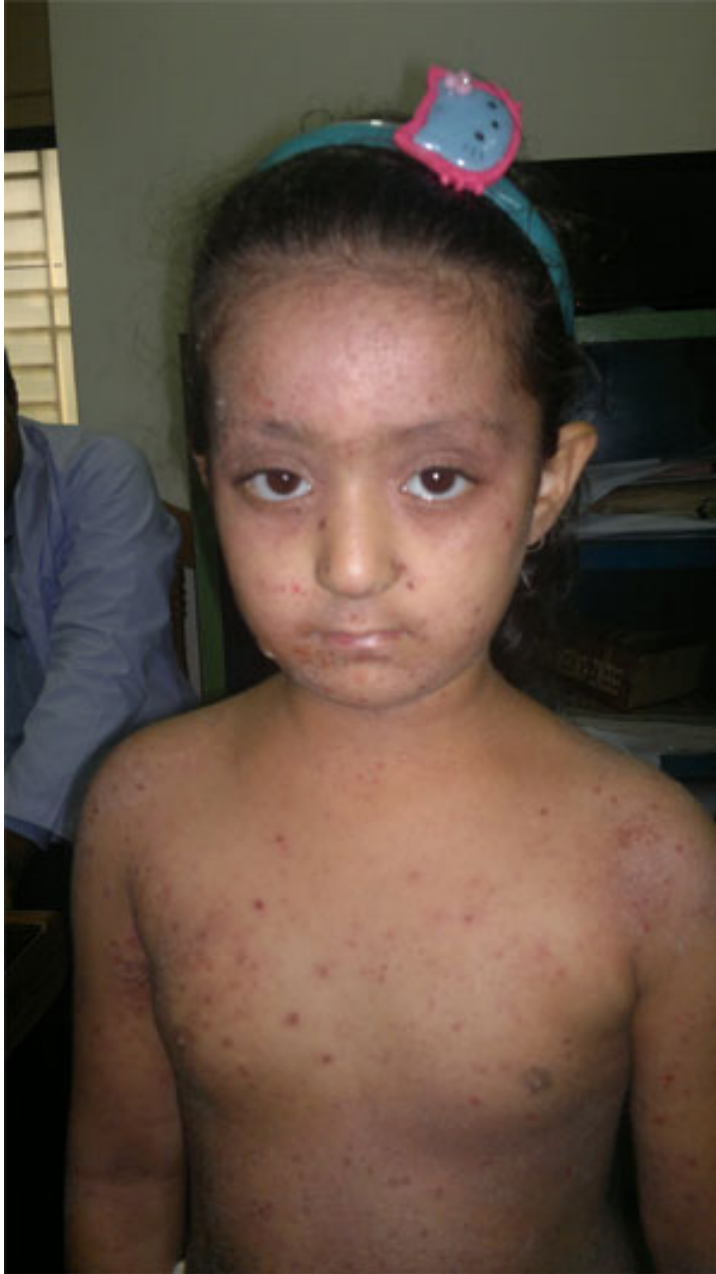

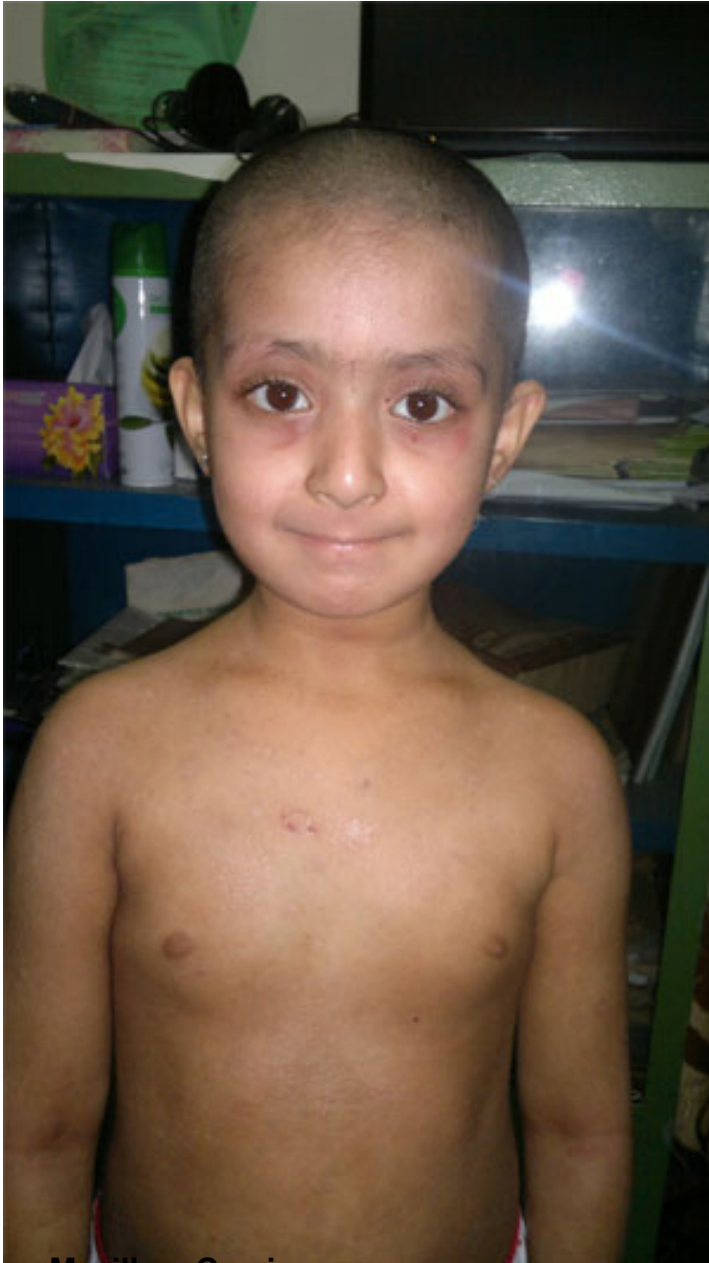

Maxillary Carcinoma



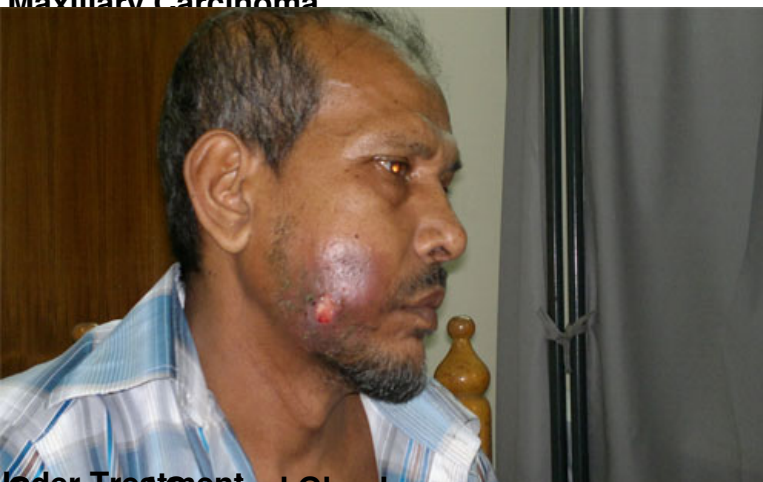

Under Treatment  
Cancer of Cervical Gland



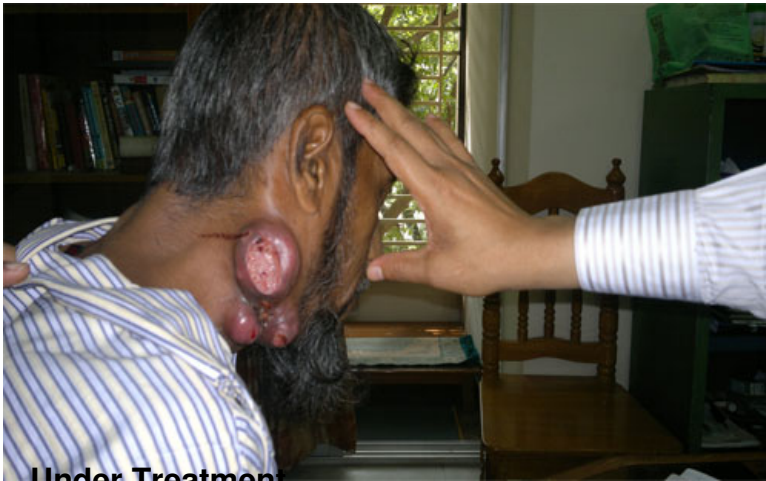

Under Treatment



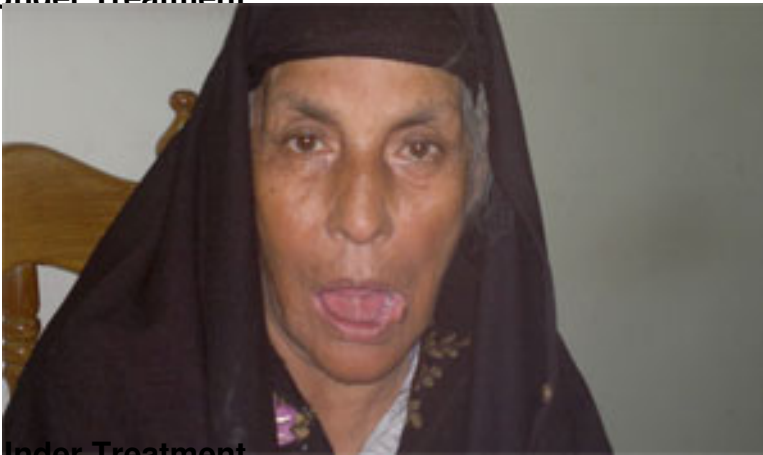

Under Treatment



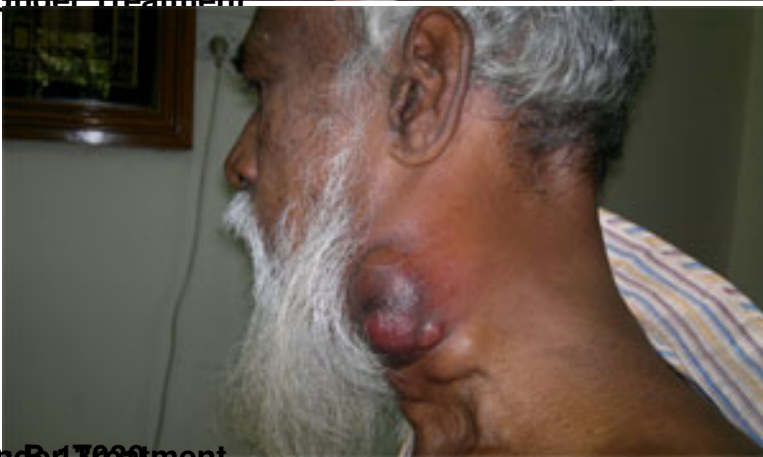

Under Treatment



Under Treatment

Skin Disease



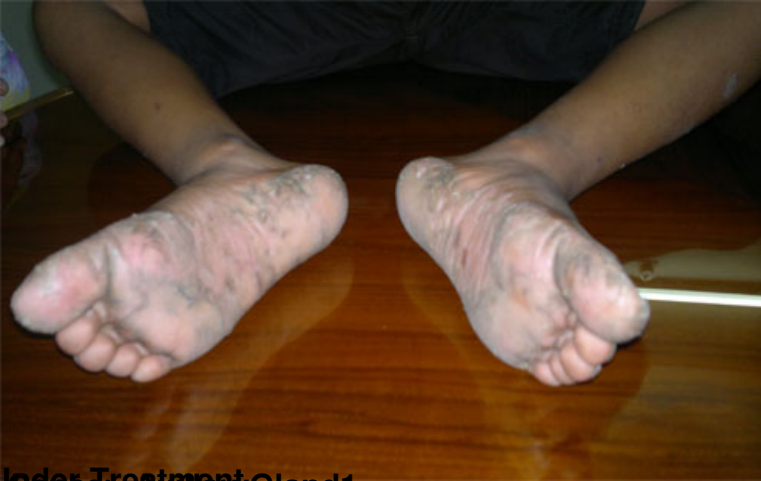

Under Treatment Gland 1



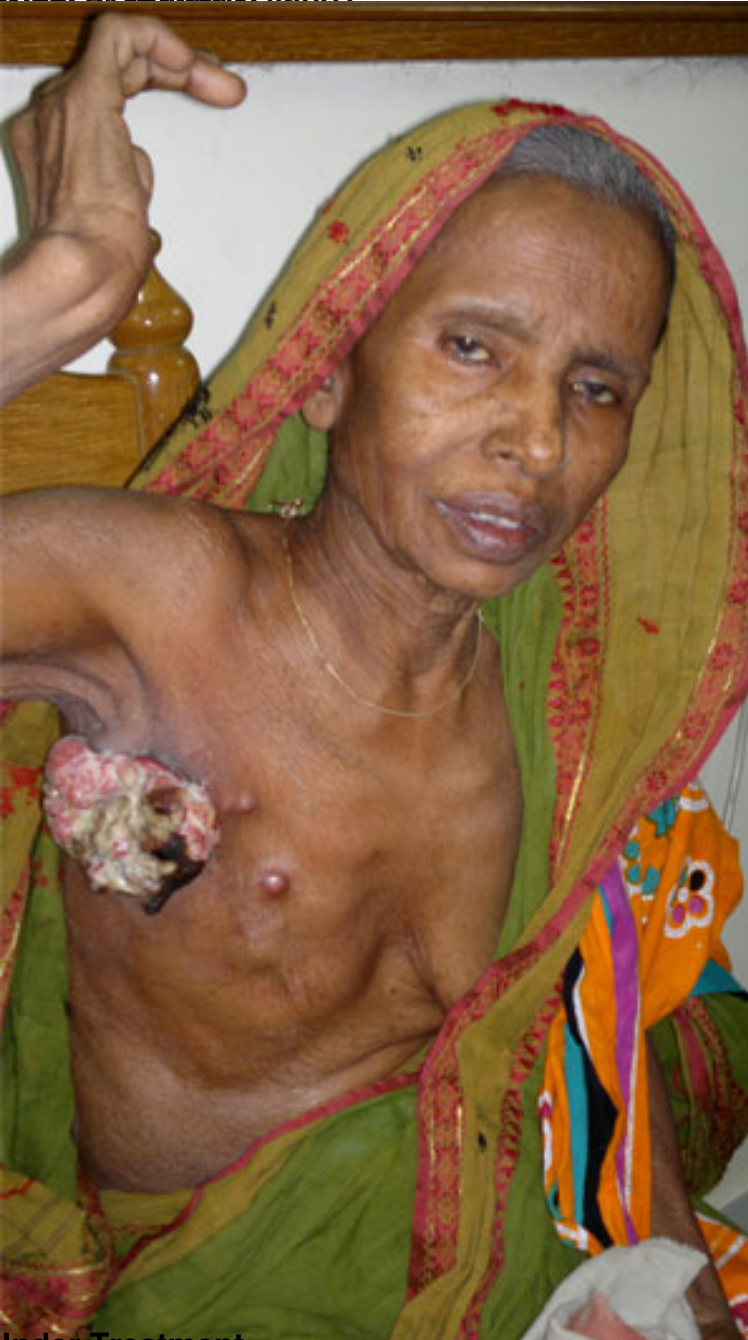

Under Treatment

